

An Insight about Cryptosporidium Infection

Samia E. Etewa, Samar Abd El-Nabi Mohamed Mahmoud, Ashraf Salah Metwally, Tahani Ismail Farag, Marwa Omar

Medical Parasitology Department, Faculty of medicine, Zagazig University, Egypt Email: samarabdelnaby@zu.edu.eg

Abstract

Humans aren't the only vertebrates susceptible to the acute gastroenteritis caused by the protozoan Cryptosporidium. Abdominal pain and diarrhoea, like those caused by a choleric infection, are classic symptoms of this illness. Parasite infections in immunocompromised hosts are often protracted and deadly. This is why cryptosporidiosis is among the most dangerous opportunistic illnesses for people with AIDS. Establishing sensitive and specific diagnostic tests for epidemiological surveillance and morbidity reduction is the best strategy for containing the infection in these patients. Here, we provide a high-level overview of Cryptosporidiosis. Also covered are the current molecular methods for detection, as well as developments in new diagnostics for cryptosporidiosis.

Keywords: cryptosporidiosis.

Introduction

Cryptosporidiosis is a worldwide infection caused by the protozoan *Cryptosporidium*, a parasite that infects many species of vertebrates, including humans, causing acute gastroenteritis, abdominal pain, and diarrhea [1]. Cryptosporidiosis is transmitted primarily through the fecal–oral route, i.e., by ingesting viable oocysts of animal and/or human origin, emitted with feces that contaminated food or water [2, 3]. Although the waterborne transmission of infectious pathogen is well documented, neither the natural reservoir nor the exact infection route of cryptosporidia is well-known [4].

Cryptosporidium was first discovered by Tyzzer in 1907 [5], but for a longtime, it was thought to be a nonpathogenic parasite. Only since 1976, it was recognized as an opportunistic pathogenic parasite, when 2 human cases of cryptosporidiosis were reported to be associated with diarrhea [6, 7]. However, *Cryptosporidium* remained unknown as a significant human pathogen of acute diarrhea disease until 1982, when it was recognized as a causative agent of self-limiting diarrhea for the general population and a life-threatening disease for immunocompromised persons such as those receiving immunosuppressive agents and acquired immunodeficiency syndrome (AIDS) patients [4, 8, 9].

The parasite completes its life cycle within a single host (monoxen cycle), alternating asexual and sexual reproduction [3, 5]. Although more than 30 species have been included in the genus *Cryptosporidium*, only 2 species, namely, *Cryptosporidium parvum* and *Cryptosporidium hominis*, commonly infect humans [10–12]. *C. parvum* is responsible for most cattle infections, and consequently, it is considered to be responsible for most zoonotic infections in humans [10]. *Cryptosporidium* spp. exhibit little host specificity, and different members of this genus have been reported to infect multiple hosts, such as mammals, marsupials, birds, reptiles, and fish [13, 14]. The intracellular protozoan parasite *Cryptosporidium* is a human and veterinary pathogen – a member of the phylum *Apicomplexa* that include other pathogens such as *Plasmodium* spp., *Eimeria* spp., *Neospora, Babesia*, and *Theileria* [15].

However, in contrast to other parasitic protozoa of this phylum, such as *Toxoplasma gondii* or *Plasmodium falciparum*, the species of the genus *Cryptosporidium* cannot be cultivated in vitro [16]. Since there is no vaccine commercially available to prevent *Cryptosporidium* infection, and these parasites have certain characteristics that make them highly contagious (i.e., survival in the environment for a long time and resistance to chlorine-based disinfectants), the only way to avoid the spreading of the parasite to other people is the introduction of preventive measures to control the transmission of the germs that are shed in feces [12]. These precautions are especially important for people with weakened immune systems [17]. Go to:

Life Cycle and Epidemiology

Infection is initiated by ingestion of oocysts, each of which contains 4 sporozoites that hatch at the intestinal level, releasing infectious sporozoites [3, 5]. After excystation, these sporozoites are ingested into a modified host membrane separated from the cytoplasm by a dense layer; then, the location of parasites within the host is not intracellular but extracytoplasmic [18]. Within the parasitophorous vacuole, the parasite undergoes asexual or schizogony reproduction, leading to the production of 8 merozoites within a type I meront [19]. The merozoites can invade the neighboring epithelial cells and propagate the infection to other sites of the intestines. During this stage, the merozoites can undergo 2 distinct replicative cycles: an asexual stage characterized by multiplication of merozoites (type I meront) and production of thin-walled oocysts that autoinfect the host and/or a sexual stage with formation of type II meront, which, after differentiation in microgametocytes and macrogametocytes, will unite to form the zygote [3]. The diploid zygote, through a process called sporogony, will form 4 sporozoites within thick or thin-walled oocysts. The thick-walled oocyst, protected by a resistant wall, after releasing in the feces is shed into the environment, ready to infect a new individual (Figure 1) [19, 20].

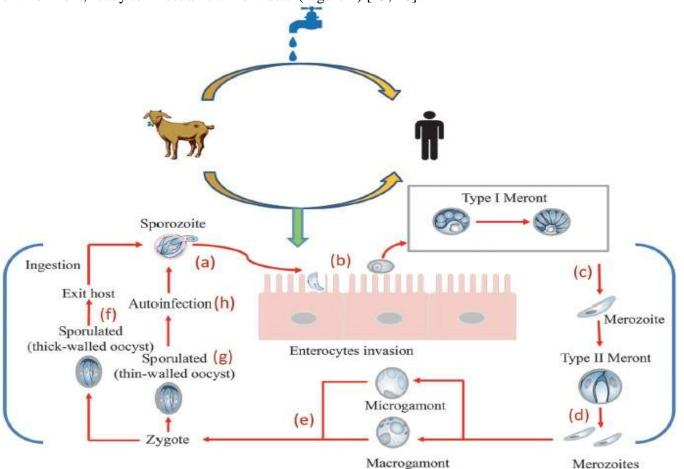

Figure 1: Cryptosporidium: source of infection and mode of transmission. Infection begins when an individual ingests protozoan oocysts that have been released into the feces from an infected human or animal. In the gastrointestinal tract, the oocysts are broken releasing 4 sporozoites (a) that invade the

mucosa to establish a cycle of repeated endogenous reinfection (endogenous autoinfection). The trophozoites remain in the apical portion of the cell (b) and undergo asexual division (merogony) to form merozoites (c). The merozoites released from type I meronts enter adjacent host cells to form type II meronts. Type II meronts do not recycle but enter host cells to form the sexual stages (d). The type II meronts form merozoites that differentiate in sexual reproductive microgamonts (male) and macrogamonts (female) (e). After fertilization, the zygote develops into resistant thick-walled oocysts (f) that are excreted from the host in the fecal material. However, some oocysts are thin-walled (g) and excyst within the same host in a process of autoinfection (h)

Although the number of worldwide reported cases of cryptosporidiosis in the last years is increased with a number of 3 cases per 100,000 population, numerous indicators (i.e., clinical symptoms) indicate that the frequency of infection is likely to be 100-fold higher than the number of reported cases [21]. The prevalence of Cryptosporidium infection is significantly lower in industrialized countries compared to developing countries since, in the latter, there are many people that still lack a basic level of drinking water and sanitation [22, 23]. In developing countries, cryptosporidiosis is rarely reported in immunocompetent persons, while this infection causes approximately 10-15% of cases of severe diarrheal illness mostly in malnourished children less than five years old [22, 23]. Cryptosporidium spp. have been isolated worldwide, and outbreaks of cryptosporidiosis associated with swimming pool or contaminated drinking water have been reported in several countries [24, 25]. Although there are more than 30 species of Cryptosporidium, only few species like C. hominis, C. parvum, C. meleagridis, C. felis, and C. canis are commonly found in people [10, 26, 27]. Among these species, C. hominis and C. parvum are most frequently found in intestinal infections in humans, although they differ in host range, with the former that infects exclusively humans, while the latter has an infectious cycle involving humans and ruminants, and thereby, usually C. parvum infects people who have close contact with large numbers of animals [28–30]. Although the transmission from animals is possible, it is very uncommon, and *Cryptosporidium* infection transmitted from sheep, horses, goats, and rodents has been rarely reported [12, 30, 31]. C. canis and C. felis, the dog- and the cat-adapted species, respectively, have been reported to cause infection in individuals without being sick at all [21, 30]. However, human infections with Cryptosporidium species from pets are very rare [10, 14].

Pathogenesis

In immunocompetent persons, Cryptosporidium infection usually produces a bout of watery diarrhea, although the infection in some persons may not lead to the symptoms [4, 23, 32]. The disease is likely underestimated, since the diarrhea usually resolves without any treatment [19]. Although even people who do not have direct contact with animals may be infected, those who have direct contact with infected animals (particularly calves) or swallow pool water or drink untreated water are at a higher risk of contracting cryptosporidiosis [22, 24, 25]. Cryptosporidium infections are also more common in individuals who are in poor health or who have weakened immune systems (e.g., human immunodeficiency virus (HIV)/ AIDS, cancer, and transplant patients) [19, 33-35]. Between the parasites that caused about 1 million deaths every year, cryptosporidiosis resulted in over 50,000 deaths [36, 37]. Moreover, Cryptosporidium is one of the most important protozoan pathogen that cause waterborne outbreaks worldwide [19, 32, 38]. Cryptosporidium lives in the intestines of the infected individuals and animals in the form of oocysts, which will be released in the feces [19]. After infection, the parasite alters the function of the intestinal barrier, increasing its permeability, absorption, and secretion of fluid and electrolytes, and thereby, the severity, persistence, and outcome of the infection depend on the degree of the immunocompromised status [39, 40]. The oocysts are very resistant to chlorine, chloramines, and chlorine dioxide, which are commonly used in methods of water system disinfection, and remain vital for infection in the environment for a long time [21]. Humans become infected with Cryptosporidium by touching anything that has come in contact with contaminated feces, although the most common mode of transmission is represented by ingestion of oocysts in contaminated food and water or air [21, 40].

Recent studies indicate that cryptosporidiosis may be transmitted by inhalation of aerosolized droplets via respiratory secretions or by coughing, in addition to the well-documented fecal–oral transmission [41]. Pulmonary infections also have been reported [41, 42].

Immunocompromised hosts are more susceptible to infection than people with a healthy immune system, and in the subjects with HIV/AIDS, the parasite often causes a chronic, prolonged form of a disease, which is difficult to treat and can even result in death [37]. In these patients, fever and malabsorption are common, and the parasite can cause inflammatory disease of the biliary tree leading to biliary tract obstruction, sclerosing cholangitis, papillary stenosis, and pancreatitis [33, 37]. For this reason, cryptosporidiosis is considered one of the riskiest opportunistic infections for patients with acquired immune deficiency syndrome [37].

Diagnosis

The diagnosis of cryptosporidiosis is usually made by microscopic detection of the parasite oocysts, oocyst antigens, or oocyst DNA in stool samples. Since the most common symptom of cryptosporidiosis is a watery diarrhea, the differential diagnosis for *Cryptosporidium* includes bacterial, viral, and parasitic enteric pathogens associated with acute diarrhea such as rotaviruses, coronaviruses, *Escherichia coli*, and *Salmonella* spp. [43, 44]. However, gastrointestinal disorders may also have noninfectious causes, such as inflammatory bowel disease in humans [45].

Diagnosis of cryptosporidiosis is usually made by microscopically identifying the presence of oocysts of 4 to 6 µm in diameter in the stool of the infected subjects [44, 46]. However, since the detection of Cryptosporidium oocysts can be difficult, three fecal samples collected on separate days should be microscopically examined for detection of oocysts prior to exclude a Cryptosporidium infection in subjects with severe diarrhea [44, 45]. In addition, for detection of oocysts in stool, sample must be concentrated using the formalin-ether sedimentation method prior to microscopic examination [47]. The oocysts of Cryptosporidium can be also observed by acid-fast (modified Ziehl-Neelsen method) or phenolauramine staining on unconcentrated fecal smears, where the oocysts stain red and bright yellow, respectively [44, 45]. However, much attention should be given to this staining since the oocysts may also appear as "ghost" cells [48]. In addition, although the oocysts of Cryptosporidium are half the size of those of Cyclospora cayetanensis (about 4-5 µm in diameter vs. 9-10 µm in diameter), another coccidian protozoan parasite that infects the intestine of humans causing acute diarrhea, much attention should be given when evaluating stool samples since the oocysts of both parasites are autofluorescent and acid-fast (Figure 2) [46, 47]. In addition, although C. cayetanensis has a life cycle similar to Cryptosporidium, its oocysts are unsporulated and not infective when shed in the feces, and thereby, direct fecal-oral transmission cannot occur [46]



Figure 2: Principal methods used for the detection of Cryptosporidium in stool samples. (A) Microscopic identification of Cryptosporidium cysts stained by modified Ziehl-Neelsen stain. Upper panel, the oocysts stain bright red against a background of blue-green fecal debris and yeasts; lower panel, colorless oocysts that have been associated with resolving infection. (B) Immunochromatographic assay for detecting Cryptosporidium oocysts in stool samples, (C) ELISA assay for the detection of Cryptosporidium antigen in stool samples, and (D) Cryptosporidium oocysts (arrows) do not stain with Lugol's iodine solution. Oocysts appears similar to yeasts but colorless. (E) PCR detection of Cryptosporidium

Although routine diagnosis of cryptosporidiosis is generally made by the microscopic identification of oocysts in fecal smears, this method, despite being easy to use and low cost, unfortunately has a low sensitivity ($\leq 30\%$). Moreover, accurate diagnosis of cryptosporidiosis using this technique is largely dependent on the experience of the microscopist.

Sensitivity can be improved by performing modified acid-fast stain, a staining generally performed if there are structures suspicious for Cryptosporidium, which has been reported to be associated with a sensitivity of 55%. However, these methods cannot distinguish between Cryptosporidium species [49, 50]. In addition to the above described methods, watery or mushy stools can be examined for the laboratory diagnosis of cryptosporidiosis using different techniques such as the enzyme-linked immunosorbent assay (ELISA) and immunochromatographic which have good sensitivity test, and specificity for detection of Cryptosporidium antigens [51-53].

Although the commercial kits have a range of sensitivities and specificities higher than that of the microscopic methods (ranging from 58 to 95%), previous studies have shown that these antigen/antibodybased detection methods are also ineffective if the burden of this parasite in the patients is below the minimum threshold [53]. In addition, these methods are more expensive than polymerase chain reaction (PCR), which is now accepted in most laboratories as the gold standard for the detection of this parasite in the stool. Previous studies have shown that compared to PCR, microscopy, ELISA, and immunochromatographic test (ICT) are less convenient in terms of cost, sensitivity, and specificity and also are more time consuming [54-56]. Although there have been important advances in diagnostic tools (i.e., the availability of multiplex PCR assays for the detection of intestinal protozoa), the accessibility to this molecular technique is limited in some labs and totally absent in others. In addition, the expense and requirement for technical expertise have limited their use particularly in high-prevalence regions such as developing countries.

Despite the global prevalence and the high impact of cryptosporidiosis, principally in immunocompromised patients, major deficiencies exist in the current control programs, especially in terms of available diagnostic tools. In addition, most common diagnostic tests tend to misdiagnose the disease in endemic areas. In particular, microscopic techniques are the most widely used method for detection of cryptosporidia in stool samples, and the diagnostic accuracy of these methods is largely dependent on the experience of the microscopist.

Since early diagnosis is the best way to fight the infection, there is a need to develop molecular techniques that are sensitive, specific, easy to perform, cost-effective, and high-throughput.

Declarations

Consent for publication: I attest that all authors have agreed to submit the work. Availability of data and material: Available Competing interests: None Funding: No fund Conflicts of interest: no conflicts of interest. References

1. Dillingham RA, Lima AA, Guerrant RL. Cryptosporidiosis: epidemiology and impact. Microbes Infect. 2002;4(10):1059–66. [PubMed] [Google Scholar]

^{1.}

- **2.** 2. Tzipori S. Introduction. Cryptosporidiosis: current trends and challenges. Microbes Infect. 2002;4(10):1045. [PubMed] [Google Scholar]
- **3.** 3. Tzipori S, Ward H. Cryptosporidiosis: biology, pathogenesis and disease. Microbes Infect. 2002;4(10):1047–58. [PubMed] [Google Scholar]
- **4.** 4. Khalil IA, Troeger C, Rao PC, Blacker BF, Brown A, Brewer TG, et al. Morbidity, mortality, and long-term consequences associated with diarrhoea from Cryptosporidium infection in children younger than 5 years: a metaanalyses study. Lancet Glob Health. 2018;6(7):e758-68. [PMC free article] [PubMed] [Google Scholar]
- **5.** 5. Tzipori S, Widmer G. A hundred-year retrospective on cryptosporidiosis. Trends Parasitol. 2008;24(4):184–9. [PMC free article] [PubMed] [Google Scholar]
- *6. 6. Meisel JL, Perera DR, Meligro C, Rubin CE. Overwhelming watery diarrhea associated with a cryptosporidium in an immunosuppressed patient. Gastroenterology.* 1976;70(6):1156–60. [PubMed] [Google Scholar]
- 7. 7. Nime FA, Burek JD, Page DL, Holscher MA, Yardley JH. Acute enterocolitis in a human being infected with the protozoan Cryptosporidium. Gastroenterology. 1976;70(4):592–8. [PubMed] [Google Scholar]
- 8. 8. Fayer R, Ungar BL. Cryptosporidium spp. and cryptosporidiosis. Microbiol Rev. 1986;50(4):458–83. [PMC free article] [PubMed] [Google Scholar]
- 9. Majeed QAH, El-Azazy OME, Abdou NMI, Al-Aal ZA, El-Kabbany AI, Tahrani LMA, et al. Epidemiological observations on cryptosporidiosis and molecular characterization of Cryptosporidium spp. in sheep and goats in Kuwait. Parasitol Res. 2018;117(5):1631–6. [PubMed] [Google Scholar]
- **10.** 10. Ryan U, Fayer R, Xiao L. Cryptosporidium species in humans and animals: current understanding and research needs. Parasitology. 2014;141(13):1667–85. [PubMed] [Google Scholar]
- **11.** In Brankston G, Boughen C, Ng V, Fisman DN, Sargeant JM, Greer AL. Assessing the impact of environmental exposures and Cryptosporidium infection in cattle on human incidence of cryptosporidiosis in Southwestern Ontario, Canada. PLoS One. 2018;13(4):e0196573. [PMC free article] [PubMed] [Google Scholar]
- **12.** 12. Thomson S, Hamilton CA, Hope JC, Katzer F, Mabbott NA, Morrison LJ, et al. Bovine cryptosporidiosis: impact, host-parasite interaction and control strategies. Vet Res. 2017;48(1):42. [PMC free article] [PubMed] [Google Scholar]
- **13.** 13. Zahedi A, Paparini A, Jian F, Robertson I, Ryan U. Public health significance of zoonotic Cryptosporidium species in wildlife: Critical insights into better drinking water management. Int J Parasitol Parasites Wildl. 2016;5(1):88–109. [PMC free article] [PubMed] [Google Scholar]
- **14.** 14. Leitch GJ, He Q. Cryptosporidiosis-an overview. J Biomed Res. 2012;25(1):1–16. [PMC free article] [PubMed] [Google Scholar]
- **15.** 15. Suarez CE, Bishop RP, Alzan HF, Poole WA, Cooke BM. Advances in the application of genetic manipulation methods to apicomplexan parasites. Int J Parasitol. 2017;47(12):701–10. [PubMed] [Google Scholar]
- **16.** *Karanis P. The truth about in vitro culture of Cryptosporidium species. Parasitology.* 2018;145(7):855–64. [PubMed] [Google Scholar]
- **17.** 17. Pumipuntu N, Piratae S. Cryptosporidiosis: A zoonotic disease concern. Vet World. 2018;11(5):681–6. [PMC free article] [PubMed] [Google Scholar]
- **18.** 18. Chalmers RM, Smith R, Elwin K, Clifton-Hadley FA, Giles M: Epidemiology of anthroponotic and zoonotic human cryptosporidiosis in England and Wales, 2004-2006. Epidemiol Infect. 2011;139(5):700–12. [PubMed] [Google Scholar]
- **19.** 19. Bouzid M, Hunter PR, Chalmers RM, Tyler KM. Cryptosporidium pathogenicity and virulence. Clin Microbiol Rev. 2013;26(1):115–34. [PMC free article] [PubMed] [Google Scholar]
- **20.** 20. Jenkins MB, Eaglesham BS, Anthony LC, Kachlany SC, Bowman DD, Ghiorse WC. Significance of wall structure, macromolecular composition, and surface polymers to the survival and transport of Cryptosporidium parvum oocysts. Appl Environ Microbiol. 2010;76(6):1926–34. [PMC free article] [PubMed] [Google Scholar]
- **21.** 21. Shrivastava AK, Kumar S, Smith WA, Sahu PS. Revisiting the global problem of cryptosporidiosis and recommendations. Trop Parasitol. 2017;7(1):8–17. [PMC free article] [PubMed] [Google Scholar]
- 22. 22. Bouzid M, Kintz E, Hunter PR. Risk factors for Cryptosporidium infection in low and middle income countries: A systematic review and metaanalysis. PLoS Neglected Trop Dis. 2018;12(6):e0006553. [PMC free article] [PubMed]

[Google Scholar]

- 23. 23. Shoultz DA, de Hostos EL, Choy RK. Addressing Cryptosporidium Infection among Young Children in Low-Income Settings: The Crucial Role of New and Existing Drugs for Reducing Morbidity and Mortality. PLoS Neglected Trop Dis. 2016;10(1):e0004242. [PMC free article] [PubMed] [Google Scholar]
- 24. Fayer R, Farley CA, Lewis EJ, Trout JM, Graczyk TK. Potential Role of the Eastern Oyster, Crassostrea virginica, in the Epidemiology of Cryptosporidium parvum. Appl Environ Microbiol. 1997;63(5):2086–8. [PMC free article] [PubMed] [Google Scholar]
- **25.** 25. Fayer R, Morgan U, Upton SJ. Epidemiology of Cryptosporidium: transmission, detection and identification. Int J Parasitol. 2000;30(12–13):1305–22. [PubMed] [Google Scholar]
- **26.** 26. Ayinmode AB, Oliveira BCM, Obebe OO, Dada-Adgebola HO, Ayede AI, Widmer G. Genotypic Characterization of Cryptosporidium Species in Humans and Peri-Domestic Animals in Ekiti and Oyo States, Nigeria. J Parasitol. 2018;104(6):639–44. [PubMed] [Google Scholar]
- 27. 27. Slapeta J: Cryptosporidiosis and Cryptosporidium species in animals and humans: a thirty colour rainbow? Int J Parasitol. 2013;43(12–13):957–70. [PubMed] [Google Scholar]
- 28. Dixon B, Parrington L, Cook A, Pintar K, Pollari F, Kelton D, et al. The potential for zoonotic transmission of Giardia duodenalis and Cryptosporidium spp. from beef and dairy cattle in Ontario, Canada. Vet Parasitol. 2011;175(1–2):20–6. [PubMed] [Google Scholar]
- **29.** Ehsan AM, Geurden T, Casaert S, Parvin SM, Islam TM, Ahmed UM, et al. Assessment of zoonotic transmission of Giardia and Cryptosporidium between cattle and humans in rural villages in Bangladesh. PLoS One. 2015;10(2):e0118239. [PMC free article] [PubMed] [Google Scholar]
- **30.** 30. Hunter PR, Thompson RC. The zoonotic transmission of Giardia and Cryptosporidium. Int J Parasitol. 2005;35(11–12):1181–90. [PubMed] [Google Scholar]
- **31.** 31. Chalmers RM, Davies AP: Minireview: clinical cryptosporidiosis. Exp Parasitol. 2010;124(1):138–46. [PubMed] [Google Scholar]
- **32.** 32. Adler S, Widerstrom M, Lindh J, Lilja M. Symptoms and risk factors of Cryptosporidium hominis infection in children: data from a large waterborne outbreak in Sweden. Parasitol Res. 2017;116(10):2613–18. [PMC free article] [PubMed] [Google Scholar]
- **33.** 33. Wang ZD, Liu Q, Liu HH, Li S, Zhang L, Zhao YK, et al. Prevalence of Cryptosporidium, microsporidia and Isospora infection in HIV-infected people: a global systematic review and meta-analysis. Parasites Vectors. 2018;11(1):28. [PMC free article] [PubMed] [Google Scholar]
- **34.** 34. Samie A, Makuwa S, Mtshali S, Potgieter N, Thekisoe O, Mbati P, et al. Parasitic infection among HIV/AIDS patients at Bela-Bela clinic, Limpopo province, South Africa with special reference to Cryptosporidium. Southeast Asian J Trop Med Public Health. 2014;45(4):783–95. [PubMed] [Google Scholar]
- **35.** 35. Florescu DF, Sandkovsky U. Cryptosporidium infection in solid organ transplantation. World J Transplant. 2016;6(3):460–71. [PMC free article] [PubMed] [Google Scholar]
- **36.** 36. Shirley DA, Moonah SN, Kotloff KL. Burden of disease from cryptosporidiosis. Curr Opin Infect Dis, 2012;25(5):555–63. [PMC free article] [PubMed] [Google Scholar]
- **37.** 37. Wang RJ, Li JQ, Chen YC, Zhang LX, Xiao LH. Widespread occurrence of Cryptosporidium infections in patients with HIV/AIDS: Epidemiology, clinical feature, diagnosis, and therapy. Acta Trop. 2018, 187:257–63. [PubMed] [Google Scholar]
- **38.** 38. Rehn M, Wallensten A, Widerstrom M, Lilja M, Grunewald M, Stenmark S, et al. Post-infection symptoms following two large waterborne outbreaks of Cryptosporidium hominis in Northern Sweden, 2010-2011. BMC Public Health. 2015;15:529. [PMC free article] [PubMed] [Google Scholar]
- **39.** 39. Kumar A, Chatterjee I, Anbazhagan AN, Jayawardena D, Priyamvada S, Alrefai WA, et al. Cryptosporidium parvum disrupts intestinal epithelial barrier function via altering expression of key tight junction and adherens junction proteins. Cell Microbiol. 2018;20(6):e12830. [PMC free article] [PubMed] [Google Scholar]
- **40.** 40. Petry F, Jakobi V, Tessema TS. Host immune response to Cryptosporidium parvum infection. Exp Parasitol. 2010;126(3):304–9. [PubMed] [Google Scholar]

- **41.** 41. Sponseller JK, Griffiths JK, Tzipori S. The evolution of respiratory Cryptosporidiosis: evidence for transmission by inhalation. Clin Microbiol Rev. 2014;27(3):575–86. [PMC free article] [PubMed] [Google Scholar]
- **42.** Reina FT, Ribeiro CA, Araujo RS, Matte MH, Castanho RE, Tanaka II, et al. Intestinal and Pulmonary Infection by Cryptosporidium Parvum in Two Patients with HIV/AIDS. Rev Inst Med Trop Sao Paulo. 2016;58:21. [PMC free article] [PubMed] [Google Scholar]
- 43. Mehta P. Laboratory diagnosis of cryptosporidiosis. J Postgrad Med. 2002;48(3):217. [PubMed] [Google Scholar]
- 44. 44. Khurana S, Chaudhary P. Laboratory diagnosis of cryptosporidiosis. Trop Parasitol. 2018;8(1):2–7. [PMC free article] [PubMed] [Google Scholar]
- **45.** 45. Omoruyi BE, Nwodo UU, Udem CS, Okonkwo FO. Comparative diagnostic techniques for cryptosporidium infection. Molecules. 2014;19(2):2674–83. [PMC free article] [PubMed] [Google Scholar]
- **46.** 46. Ahmed SA, Karanis P. Comparison of current methods used to detect Cryptosporidium oocysts in stools. Int J Hyg Environ Health. 2018;221(5):743–63. [PubMed] [Google Scholar]
- **47.** 47. Pacheco FT, Silva RK, Martins AS, Oliveira RR, Alcantara-Neves NM, Silva MP, et al. Differences in the detection of Cryptosporidium and Isospora (Cystoisospora) oocysts according to the fecal concentration or staining method used in a clinical laboratory. J Parasitol. 2013;99(6):1002–8. [PubMed] [Google Scholar]
- **48.** 48. Vanathy K, Parija SC, Mandal J, Hamide A, Krishnamurthy S. Detection of Cryptosporidium in stool samples of immunocompromised patients. Trop Parasitol. 2017;7(1):41–6. [PMC free article] [PubMed] [Google Scholar]
- **49.** Elsafi SH, Al-Maqati TN, Hussein MI, Adam AA, Hassan MM, Al Zahrani EM. Comparison of microscopy, rapid immunoassay, and molecular techniques for the detection of Giardia lamblia and Cryptosporidium parvum. Parasitol Res. 2013;112(4):1641–6. [PubMed] [Google Scholar]
- **50.** 50. McHardy IH, Wu M, Shimizu-Cohen R, Couturier MR, Humphries RM. Detection of intestinal protozoa in the clinical laboratory. J Clin Microbiol. 2014;52(3):712–20. [PMC free article] [PubMed] [Google Scholar]
- **51.** Agnamey P, Sarfati C, Pinel C, Rabodoniriina M, Kapel N, Dutoit E, et al. Evaluation of four commercial rapid immunochromatographic assays for detection of Cryptosporidium antigens in stool samples: a blind multicenter trial. J Clin Microbiol. 2011;49(4):1605–7. [PMC free article] [PubMed] [Google Scholar]
- **52.** *S2. Christy NC, Hencke JD, Escueta-De Cadiz A, Nazib F, von Thien H, Yagita K, et al. Multisite performance evaluation of an enzyme-linked immunosorbent assay for detection of Giardia, Cryptosporidium, and Entamoeba histolytica antigens in human stool. J Clin Microbiol. 2012;50(5):1762–3. [PMC free article] [PubMed] [Google Scholar]*
- **53.** 53. Hawash Y. Evaluation of an immunoassay-based algorithm for screening and identification of giardia and cryptosporidium antigens in human faecal specimens from saudi arabia. J Parasitol Res. 2014;2014:213745. [PMC free article] [PubMed] [Google Scholar]
- 54. 54. Friesen J, Fuhrmann J, Kietzmann H, Tannich E, Muller M, Ignatius R. Evaluation of the Roche LightMix Gastro parasites multiplex PCR assay detecting Giardia duodenalis, Entamoeba histolytica, cryptosporidia, Dientamoeba fragilis, and Blastocystis hominis. Clin Microbiol Infect. 2018;24(12):1333–7. [PubMed] [Google Scholar]
- **55.** Laude A, Valot S, Desoubeaux G, Argy N, Nourrisson C, Pomares C, et al. Is real-time PCR-based diagnosis similar in performance to routine parasitological examination for the identification of Giardia intestinalis, Cryptosporidium parvum/Cryptosporidium hominis and Entamoeba histolytica from stool samples? Evaluation of a new commercial multiplex PCR assay and literature review. Clin Microbiol Infect. 2016;22(2):190 e191–8. [PubMed] [Google Scholar]
- **56.** 56. Autier B, Belaz S, Razakandrainibe R, Gangneux JP, Robert-Gangneux F. Comparison of three commercial multiplex PCR assays for the diagnosis of intestinal protozoa. Parasite. 2018;25:48. [PMC free article] [PubMed] [Google Scholar]